



**Reason** Varicose vein  
**Outcome** Incompetence

	<b>Right</b>		<b>Left</b>	
<b>Deep Veins</b>	<b>Patency</b>	<b>Competency</b>	<b>Patency</b>	<b>Competency</b>
Common Iliac Vein				
External Iliac Vein				
Internal Iliac Vein				
Common Femoral Vein	Widely Patent	Competent		
Profunda Vein	Widely Patent	Competent		
Superficial Femoral Vein	Widely Patent	Competent		
Popliteal Vein	See Notes			
Posterior Tibial Vein	See Notes			
Anterior Tibial Vein	See Notes			
Peroneal Vein	See Notes			
Soleal Vein	See Notes			
Gastrocnemius	See Notes			
<b>Superficial Veins</b>				
Saphenofemoral Junction	Patent	Incompetent		
L Saphenous Vein Above	Patent	Incompetent		
L Saphenous Vein Below	Patent	Incompetent		
Vein of Giacomini	Patent	Competent		
Saphenopopliteal Junction	Patent	Competent		
S Saphenous Vein	Patent	Competent		
<b>Evidence of D.V.T.</b>				
Above the knee	No			
Popliteal	No			
Below the knee	No			

**Notes****RIGHT LOWER LIMB VENOUS DUPLEX ASSESSMENT**

\*Unable to fully assess deep veins due to patient feeling unwell\*

Iliac veins not viewed. Flow in the common femoral vein is phasic with respiration and demonstrates a normal response on Valsalva manoeuvre, suggesting proximal vein patency.  
The CFV, PFV and SFV appear widely patent and competent with no evidence of previous DVT.  
All other deep veins not assessed due to patient not feeling well due to pain and discomfort from the calf augmentation.

SFJ is patent and incompetent.  
LSV is patent and incompetent in the thigh.

Assessed by Ranit Shail, MCVS

Printed on 04/08/2024 at 8:12 pm

Checked by



Patient **Robert Wooding**  
D.O.B. **02/08/1963**

NHS No **482 174 6522**  
Patient Ref **FYC34503586**

Incompetent branch noted at knee crease, forming calf varicosities. Isolated competency noted.

Incompetent branch noted at ~36cm from MM.

LSV is patent and incompetent in the proximal and mid calf.

Incompetent branch noted at ~15cm from MM.

LSV is patent and competent in the distal calf.

LSV measures:

Thigh - 0.97, 0.90 and 0.97cm

Calf - 0.82, 0.71 and 0.47cm

SPJ is patent and competent.

SSV is patent, competent and is continuous with a competent vein of Giacomini.

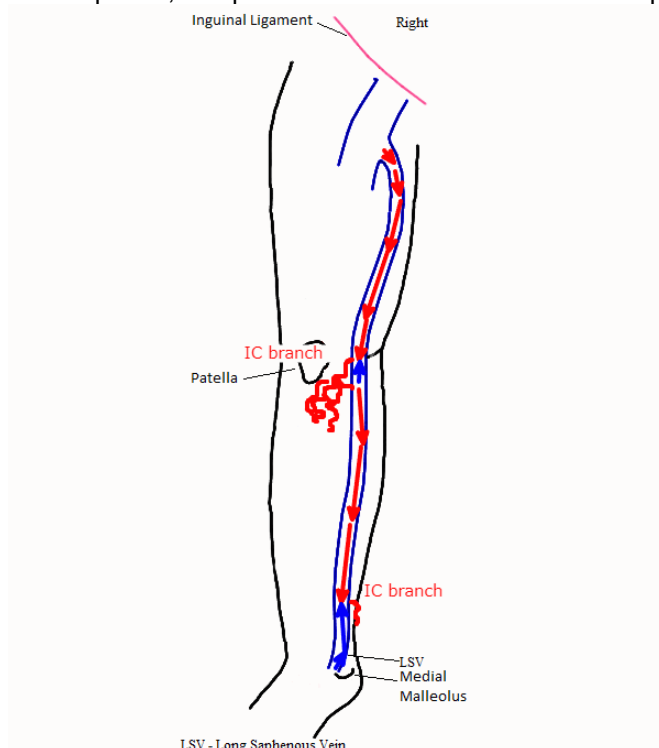

Assessed by **Ranit Shail, MCVS**

Printed on 04/08/2024 at 8:12 pm

Checked by \_\_\_\_\_

Please note, this is a technical report to be interpreted by a medical professional. If you are a patient reading the report and require further help, please discuss the report with the person who referred you for the examination.